

**ARNOLD** 14 Week Puppy



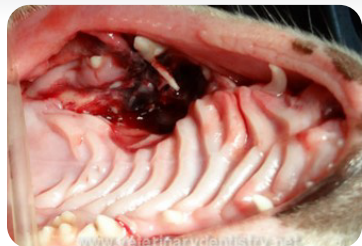

PRESENTING TRAUMA



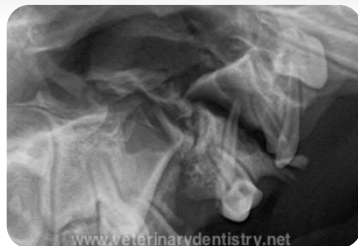

PRE-OP



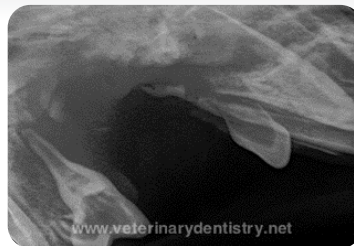

INTRA-OP FRAGMENTS REMOVED

**DX:**  
Severe penetrating trauma and caudal fracture to right palate from dog bite.



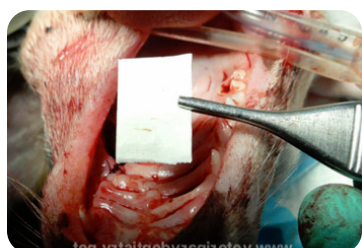

OSSFIFLEX MEMBRANE



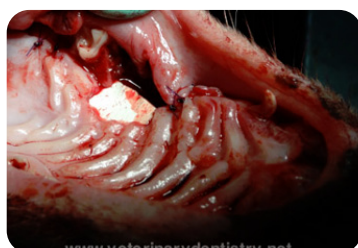

ROSTRAL & CAUDAL CLOSURES



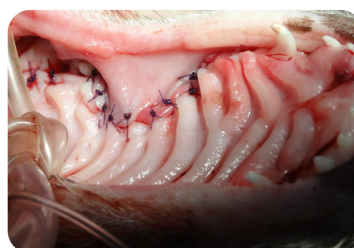

TENSION-FREE

**PROCEDURE:**  
Repair of penetration with Ossiflex membrane.

**8 WEEK FOLLOW UP**



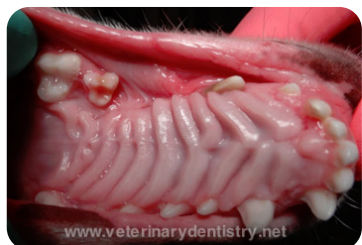

8 WEEKS FOLLOW UP



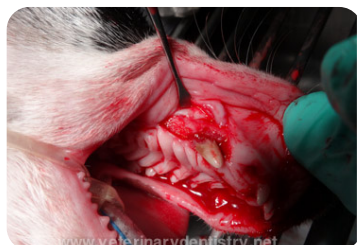

INTRA-OP TO REMOVE  
DECIDUOUS ROOT TIP



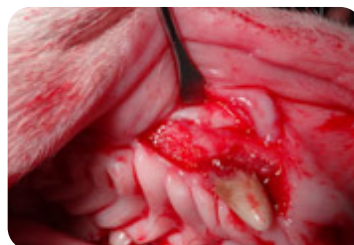

CLOSE UP SHOWS  
NEW BONE FORMATION

**OBSERVATION:**  
Good bone growth and closure of penetration by 8 weeks.



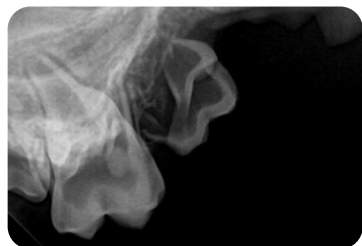

DECIDUOUS PREMOLAR &  
CANINE ROOT TIP STILL PRESENT



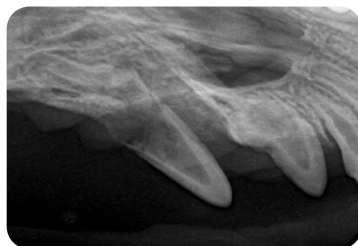

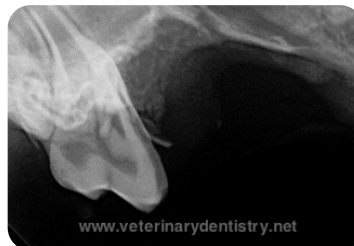

FINAL APPEARANCE OF BONE GROWTH  
AFTER EXTRACTION AT 8 WEEKS

